

# WEB-BASED RESOURCES IN OPHTHALMOLOGY: RESOURCES & STRATEGIES

Pamela C. Sieving, MA, MS  
National Institutes of Health  
Bethesda, Maryland

EVER 2006

# OBJECTIVES

- Medline and PubMed
- Other bibliographic databases
- Google Scholar, Windows Live
- Citations and Impact Factors
- Evidence-based medicine resources
- Genetics & bioinformatics for you (and your patients)
- Institutional Repositories

“An old tradition and a new  
technology have converged to make  
possible an unprecedented public  
good”

Budapest Open Access Initiative, 2002

# MEDLINE

- Index Medicus electronic, 1966—

# PubMed

- Medline
- In-process Medline records
- "Old Medline"
- Additional content
- Links
  - Genetics files
  - Books
- Related Records

# PubMed Searches



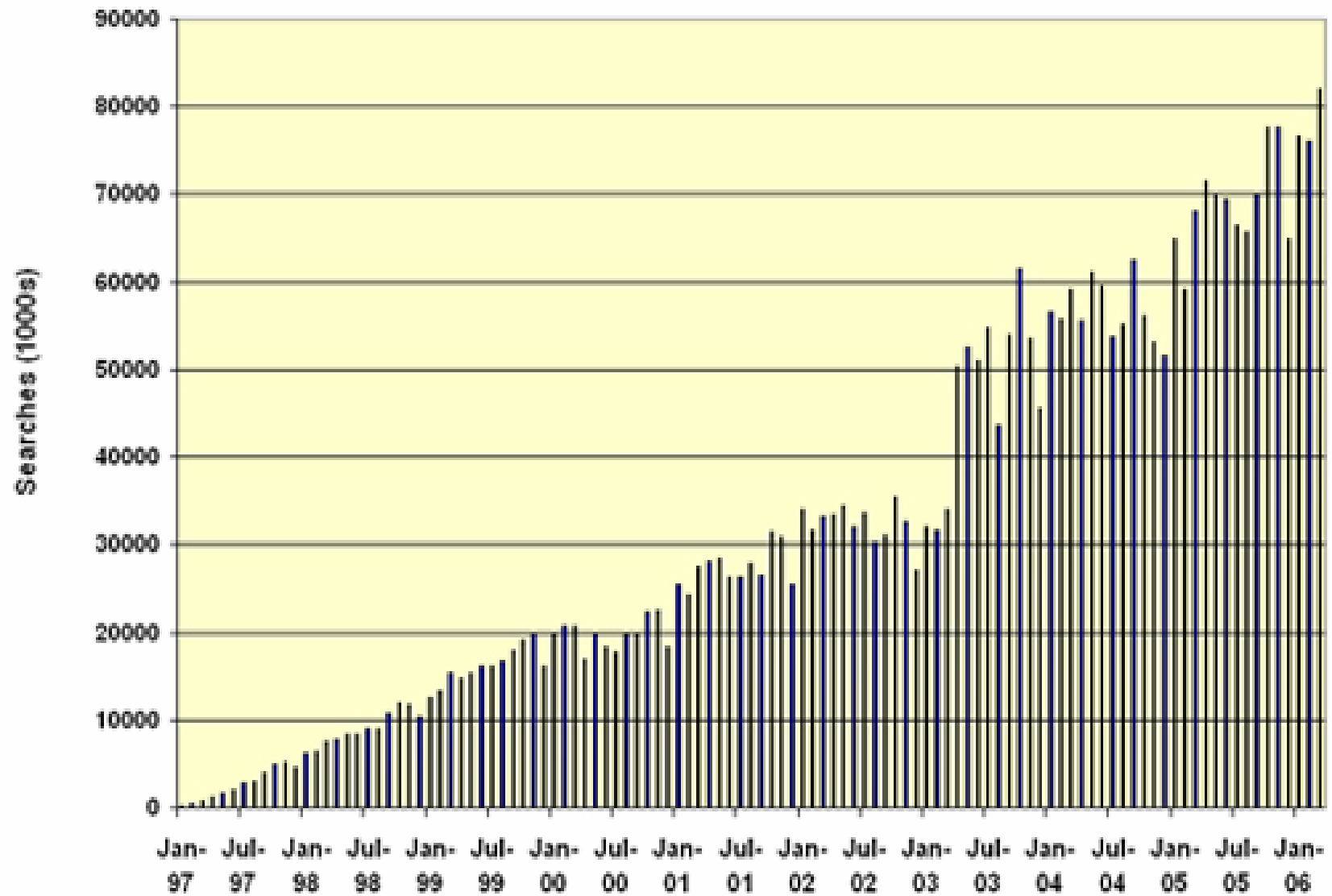

Address

Google

QUOSA Search in: PubMed Retrieve 35 PDF articles To Citations



NCBI



PubMed

A service of the National Library of Medicine  
and the National Institutes of Health

www.pubmed.gov

My NCBI

Welcome pcsieving. [\[Sign Out\]](#)

All Databases PubMed Nucleotide Protein Genome Structure OMIM PMC Journals Books

Search PubMed for

Limits Preview/Index History Clipboard Details

- To get started, enter one or more search terms.
- Search terms may be [topics](#), [authors](#) or [journals](#).



NIH  
MANUSCRIPT  
SUBMISSION  
SYSTEM

**Need help submitting your manuscript to the NIH? Help has arrived!**

Read the [NIHMS System User's Guide to Submitting a Manuscript](#).

To submit a manuscript, please go to [nihms.nih.gov](http://nihms.nih.gov).

Refer to the [NIH Public Access Policy](#) for additional information. If you need further assistance, please contact the NIHMS [help desk](#).

PubMed is a service of the [U.S. National Library of Medicine](#) that includes over 16 million citations from MEDLINE and other life science journals for biomedical articles back to the 1950s. PubMed includes links to full text articles and other related resources.

About Entrez

Text Version

Entrez PubMed

Overview

Help | FAQ

Tutorials

New/Noteworthy 

E-Utilities

PubMed Services

Journals Database

MeSH Database

Single Citation

Matcher

Batch Citation Matcher

Clinical Queries

Special Queries

LinkOut


PubMed	Nucleotide	Protein	Genome	Structure	OMIM	PMC	Journals	Books
--------	------------	---------	--------	-----------	------	-----	----------	-------

▼ for retinoschisis   [Save Search](#)


Display  Show  Sort by  Send to

All: 638


Items 1 - 20 of 638 Page  of 32 [Next](#)

☐ 1: [Gehrig A, Janssen A, Horling F, Grimm C, Weber BH.](#)  
 The role of caspases in photoreceptor cell death of the retinoschisin-deficient mouse.  
 Cytogenet Genome Res. 2006;115(1):35-44.  
 PMID: 16974082 [PubMed - in process]


Related Articles, Links

☐ 2: [Apushkin MA, Fishman GA.](#)  
 Use of dorzolamide for patients with x-linked retinoschisis.  
 Retina. 2006 Sep;26(7):741-5.  
 PMID: 16963845 [PubMed - in process]

Related Articles, Links

☐ 3: [Prenner JL, Capone A Jr, Ciaccia S, Takada Y, Sieving PA, Trese MT.](#)  
 CONGENITAL X-LINKED RETINOSCHISIS CLASSIFICATION SYSTEM.  
 Retina. 2006 Sep;26(7 SUPPLEMENT):S61-S64.  
 PMID: 16946682 [PubMed - as supplied by publisher]

Related Articles, Links

☐ 4: [Joshi MM, Drenser K, Hartzer M, Dailey W, Capone A Jr, Trese MT.](#)  
 Intraventricular cavity fluid composition in congenital x-linked retinoschisis

Related Articles, Links



[Limits](#)
[Preview/Index](#)
[History](#)
[Clipboard](#)
[Details](#)

Display [AbstractPlus](#) Show [20](#) Sort by [Send to](#)

All: 1

☐ 1: [Cytogenet Genome Res.](#) 2006;115(1):35-44.



[Links](#)

### The role of caspases in photoreceptor cell death of the retinoschisin-deficient mouse.

[Gehrig A](#), [Janssen A](#), [Horling F](#), [Grimm C](#), [Weber BH](#).

Institute of Human Genetics, University of Regensburg, Regensburg, Germany.

Early schisis cavities in the retinal bipolar cell layer accompanied by progressive loss of cone and rod photoreceptor cells are the hallmark of the retinoschisin-deficient (Rs1h(-/Y)) murine retina. With this study we aimed at elucidating the molecular events underlying the photoreceptor cell death in this established murine model of X-linked juvenile [retinoschisis](#). We show that photoreceptor degeneration in the Rs1h(-/Y) mouse is due to apoptotic events peaking around postnatal day 18. Cell death is accompanied by increased expression of initiator and inflammatory caspases but not by downstream effector caspases. The strong induction of caspase-1 (Casp1) prompted us to explore its involvement in the apoptotic process. We therefore generated double knock-out mice deficient for both retinoschisin and Casp1. No direct influence of the Casp1 genotype on apoptosis could be identified although striking differences in the overall number of resident microglia were observed independent of the Rs1h genotype. Copyright (c) 2006 S. Karger AG, Basel.

PMID: 16974082 [PubMed - in process]

### Related Links

- ▶ RS-1 Gene Delivery to an Adult Rs1h Knockout Mouse Model Restores ERG b-W [Invest Ophthalmol Vis Sci. 2004]
- ▶ Caspase-3 inhibitor reduces apoptotic photoreceptor cell death during inherited retinal degen [Mol Vis. 2003]
- ▶ Inactivation of the murine X-linked juvenile [retinoschisis](#) gene, Rs1h, [Proc Natl Acad Sci U S A. 2002]
- ▶ Multiple, parallel cellular suicide mechanisms participate in photoreceptor cell dei [Exp Eye Res. 2006]
- ▶ Effect of steroidal and non-steroidal drugs on the microglia activation pattern and [Ophthalmic Res. 2005]
- ▶ [See all Related Articles...](#)

J Child Neurol. 2006 Apr;21(4):330-333.

PMID: 16901436 [PubMed - as supplied by publisher]

- 12: [Dodds JA, Srivastava AK, Holden KR.](#)



Unusual phenotypic expression of an XLRS1 mutation in X-linked juvenile retinoschisis.

J Child Neurol. 2006 Apr;21(4):331-3.

PMID: 16900931 [PubMed - indexed for MEDLINE]

- 13: [Iannaccone A, Mura M, Dyka FM, Ciccarelli ML, Yashar BM, Ayyagari R, Jablonski MM, Molday RS.](#)



An unusual X-linked retinoschisis phenotype and biochemical characterization of the W112C RS1 mutant.

Vision Res. 2006 Oct;46(22):3845-52. Epub 2006 Aug 1.

PMID: 16884758 [PubMed - in process]

- 14: [Garg SJ, Lee HC, Grand MG.](#)



Bilateral macular detachments in X-linked retinoschisis.

Arch Ophthalmol. 2006 Jul;124(7):1053-5. No abstract available.

PMID: 16832033 [PubMed - indexed for MEDLINE]

- 15: [Koh HJ, Jwa NS, Kim SS, Lee SC, Kwon OW.](#)



A novel mutation in the XLRS1 gene in a Korean family with X-linked retinoschisis.

Korean J Ophthalmol. 2006 Mar;20(1):62-4.

PMID: 16768192 [PubMed - indexed for MEDLINE]

- 16: [Brasil OF, Brasil MV, Japiassu RM, Biancardi AL, Souza DD, Oliveira RC, Moraes HV Jr.](#)



[Fundus changes evaluation in degenerative myopia]

Arq Bras Oftalmol. 2006 Mar-Apr;69(2):203-6. Epub 2006 May 8. Portuguese.

PMID: 16699671 [PubMed - in process]

- 17: [Shukla D, Naresh KB, Rajendran A, Kim R.](#)



Macular hole secondary to X-linked retinoschisis.

Related Articles, Links

- Links**
- ▶ Gene
  - ▶ Gene (GeneRIF)
  - ▶ HomoloGene
  - ▶ Nucleotide (RefSeq)
  - ▶ OMIM (calculated)
  - ▶ Protein (RefSeq)
  - ▶ UniGene
  - ▶ Nucleotide
  - ▶ Protein
  - ▶ GEO Profiles
  - ▶ Books
  - ▶ LinkOut

Related Articles, Links

Related Articles, Links

Related Articles, Links

- 39: [Ophthalmic Genet.](#) 2005 Sep;26(3):111-7.

[Related Articles, Links](#)



**Juvenile X-linked retinoschisis with normal scotopic b-wave in the electroretinogram at an early stage of the disease.**

[Eksandh L](#), [Andreasson S](#), [Abrahamson M](#).

Department of Ophthalmology, University Hospital of Lund, Sweden. [louise.eksandh@telia.com](mailto:louise.eksandh@telia.com)

**PURPOSE:** To report four cases of genetically verified juvenile X-linked retinoschisis (XLRs) with normal scotopic b-waves in full-field ERG, including one patient with a novel mutation (W50X) in the RS1 gene. **METHODS:** Four XLRs patients from different families were examined with regard to visual acuity, kinetic perimetry, fundus photography, full-field ERG, and OCT. Two of these patients were also examined with multifocal-ERG (mfERG). Mutations in the RS1 gene were identified by sequence analysis. **RESULTS:** The full-field ERG presented normal b-wave amplitudes on scotopic white-light stimulation. OCT and mfERG presented macular schisis and macular dysfunction. Genetic analysis revealed a deletion of exon 1 and the promotor region in one patient and mutations giving rise to the amino acid substitutions R209C and W96R in two others. The fourth patient carried a novel mutation in exon 3 of the RS1 gene (nt 149 G-->A), causing the introduction of a stop codon after amino acid 49 in the RS protein. **CONCLUSION:** Four young males with XLRs did not present with reduction in the scotopic b-wave amplitude on full-field ERG, which is otherwise often considered to be characteristic of the disease. Full-field ERG and molecular genetic analysis of the RS1 gene still remain the most important diagnostic tools for this retinal disorder, although the OCT can be a valuable complement in order to make the diagnosis at an early stage.

**KEY WORDS:**

gene still remain the most important diagnostic tools for this retinal disorder, although the OCT can be a valuable order to make the diagnosis at an early stage.

MeSH Terms:

- [Child](#)
- [DNA Mutational Analysis](#)
- [Dark Adaptation](#)
- [Electroretinography\\*](#)
- [Exons/genetics](#)
- [Eye Proteins/genetics](#)
- [Humans](#)
- [Male](#)
- [Mutation](#)
- [Perimetry](#)
- [Photic Stimulation](#)
- [Photoreceptors, Vertebrate/physiology\\*](#)
- [Research Support, Non-U.S. Gov't](#)
- [Retinoschisis/genetics](#)
- [Retinoschisis/physiopathology\\*](#)
- [Tomography, Optical Coherence](#)
- [Visual Acuity](#)

Substances:

- [Eye Proteins](#)
- [RS1 protein, human](#)







genetics



## OMIM Statistics for September 29, 2006

### Number of Entries

	Autosomal	X-Linked	Y-Linked	Mitochondrial	Total
* Gene with known sequence	<a href="#">10447</a>	<a href="#">483</a>	<a href="#">48</a>	<a href="#">37</a>	<a href="#">11015</a>
+ Gene with known sequence and phenotype	<a href="#">351</a>	<a href="#">33</a>	0	0	<a href="#">384</a>
# Phenotype description, molecular basis known	<a href="#">1795</a>	<a href="#">157</a>	<a href="#">2</a>	<a href="#">26</a>	<a href="#">1980</a>
≈ Mendelian phenotype or locus, molecular basis unknown	<a href="#">1415</a>	<a href="#">137</a>	<a href="#">4</a>	0	<a href="#">1556</a>
Other, mainly phenotypes with suspected mendelian basis	<a href="#">2029</a>	<a href="#">144</a>	<a href="#">2</a>	0	<a href="#">2175</a>
<b>Total</b>	<a href="#">16037</a>	<a href="#">954</a>	<a href="#">56</a>	<a href="#">63</a>	<a href="#">17110</a>

# What is a digital resource?

- electronic books
- online journals
- audio files (e.g., wav, mp3)
- images (e.g., tiff, gif)
- movies (e.g., mpeg, quicktime)
- reference texts (e.g., dictionaries, directories)
  - (from OAI STER)

oaister

Address

http://oaister.umdl.umich.edu/o/oaister/

Google

oaister

Go

ABC

Check

AutoLink

AutoFill

S

QUOSA

Search in:

PubMed

Retrieve

35

PDF articles

To Citations

Search for Digital Resources

Browse Institutions / Data Providers

Future Search Improvements

Background / Project Description

Information for Potential Data Providers

Using OAister Metadata Outside this Interface

Collection Development Policy

Staff

**OAister** is a project of the [University of Michigan Digital Library Production Service](#). Our goal is to create a collection of previously difficult-to-access, academically-oriented digital resources ([what are digital resources? why is the "freely-available" designation gone?](#)) that are easily searchable by anyone.

OAister will next be updated on **October 6**.

Well-behaved repositories (without XML or UTF-8 errors) are updated on a weekly basis on Wednesdays. All other repositories are updated the first week of a month.

Go to search now...

**9,417,772 records** from **680 institutions**  
(updated 27 September 2006)

**New institutions harvested recently:**  
DigitalCommons@Simmons // Digital Library of Malopolska // EagleSpace at Eastern Michigan University // ELPUB Digital Library // Hrcak: Portal Znanstvenih Casopisa Republike Hrvatske // ScholARchive // ScholarWorks@UMass Amherst // Swinburne Research Bank // The University of Chicago Press Journals Division

For more on how to search, see our [search help](#) page.

Learn [more about a particular institution](#) we are gathering records from. [To see statistics on our growth](#).

[add to bookbag](#)

Title	Evaluation of the visual pathway with ERG, mfERG and mfVEP in inherited eye disorders
Author/Creator	Gränse, Lotta
Publisher	Lunds universitet/Dept of Ophthalmology, <b>Lund</b> University
Year	2006-03-24
Resource Type	text.thesis.doctoral
Language	English
Note	<p>This thesis will describe the clinical phenotypes, with emphasis on electrophysiology, in patients with different hereditary eye diseases and to further evaluate and modify the mfVEP technique for clinical use. Bothnia Dystrophy is a tapetoretinal disorder with a mutation in the RLBP1 gene. Early in the disease the fundus may have a normal appearance. The full-field ERG demonstrates an absence of the rod response but normal amplitudes for the cones. However, after prolonged dark adaptation the rods recover completely. MfERG can be used for objective documentation of the disturbed <b>macular</b> function. Patients with retinitis pigmentosa may not always follow the typical natural course of the disorder with progressive loss of the central visual fields, which may in some patients remain unaffected for several decades. MfERG and mfVEP may be of clinical use in evaluating remaining visual function in these patients. Patients with dominant optic atrophy and a known mutation in the OPA-1 gene have a very variable clinical phenotype. MfVEP and ocular blood flow measurements are two new methods for improved identification and characterization of this disorder. A patient with a known mutation for Leber's hereditary optic neuropathy (LHON) was followed during the acute stage of the disease with mfVEP, demonstrating a correlation to the progression of the disease. The mfVEP may be of clinical value as an objective method for monitoring the course of this disease. MfVEP demonstrates the cortical response corresponding to the central visual field. An improvement for the clinical value of the method was the use of an IR-camera for both stimulation and for controlling the fixation. By introducing a two channel system it was possible to describe the uncrossed/crossed visual pathways and analyze inter-ocular differences.</p>
Subject	Oftalmologi; Full-field ERG; multifocal ERG; multifocal VEP; Bothnia Dystrophy; Retinitis pigmentosa; Dominant optic atrophy; Leber's hereditary optic neuropathy
URL	<a href="http://theses.lub.lu.se/postgrad/search.tkl?field_query1=pubid&amp;query1=med_1266&amp;recordformat=display">http://theses.lub.lu.se/postgrad/search.tkl?field_query1=pubid&amp;query1=med_1266&amp;recordformat=display</a>
Institution	<b>Lund</b> University Dissertations, Scripta Academica Lundensis

	protein associated with a retinal dystrophy.
Subject	REPORTS
URL	<a href="http://hmg.oxfordjournals.org/cgi/content/short/9/12/1873">http://hmg.oxfordjournals.org/cgi/content/short/9/12/1873</a>
URL	<a href="http://dx.doi.org/10.1093/hmg/9.12.1873">http://dx.doi.org/10.1093/hmg/9.12.1873</a>
Rights	Copyright (C) 2000, Oxford University Press
Institution	HighWire Press, Stanford University

#### Record 9 of 12

[add to bookbag](#)

Title	<b>Retinoschisis:</b> Perimetry as a Clue to Diagnosis
Author/Creator	Sullivan, Garrett L.; von Pirquet, Silvio R.
Resource Type	Text
Language	English
Subject	Papers
URL	<a href="http://www.pubmedcentral.gov/articlerender.fcgi?artid=1316399">http://www.pubmedcentral.gov/articlerender.fcgi?artid=1316399</a>
Institution	PubMed Central (PMC)

#### Record 10 of 12

[add to bookbag](#)

Title	Three novel mutations in the X-linked juvenile <b>retinoschisis</b> (XLRS1) gene and a novel homozygous mutation in the fundus albipunctatus (RDH5) gene; 若年性網膜分層症及び白点状眼底における、新規遺伝子変異; ジャクネンセイ モウマク ブンリショウ オヨビ ハクテンジョウ ガンテイ ニオケル、シンキイ デンシ ヘンイ
Author/Creator	佐藤, 正樹
Contributor	Sato, Masaki
Contributor	サトウ マサキ



Search

PubMed  
Central

Journal List

## Transactions of the American Ophthalmological Society



Published continuously since 1864

Journal List &gt; Trans Am Ophthalmol Soc &gt; v.59; 1961

■ Summary

Selected References

Page Browse

PDF (2.5M)

Contents

Archive

## Related material:

PubMed related arts

GO

## PubMed articles by:

Sullivan, G.

von Pirquet, S.

Trans Am Ophthalmol Soc

Trans Am Ophthalmol Soc. 1961; 59: 80-95.

[Copyright notice](#)

## Retinoschisis: Perimetry as a Clue to Diagnosis

Garrett L. Sullivan and Silvio R. von Pirquet

▶ This article has been [cited by](#) other articles in PMC.

## Full text

Full text is available as a scanned copy of the original print version. Get a printable copy (PDF file) of the [complete article](#) (2.5M), or see the PubMed citation or the full text of some [References](#) or click on a page below to browse page by page.



# Stuff

- [Academic.live.com/](http://Academic.live.com/)
- [Genetests.org](http://Genetests.org)
- <http://oaister.umd.umich.edu/>









